Laryngology & Otology

cambridge.org/jlo

Main Article

Prof S I Cho takes responsibility for the integrity of the content of the paper

Cite this article: Alanazy S, Kim H, Nam G-S, Kim HC, Cho SI. Radiological dimensions of the Eustachian tube in patients with adhesive otitis media. *J Laryngol Otol* 2023;**137**:520–523. https://doi.org/10.1017/S0022215122001645

Accepted: 5 July 2022 First published online: 11 July 2022

Key words:

Otitis Media; Eustachian Tube; Dimension; Temporal Bone; Computed Tomography, X-Ray

Author for correspondence:

Prof Sung Il Cho, Department of Otolaryngology – Head and Neck Surgery, Chosun University, College of Medicine, 365 Pilmun-daero, Dong-gu, Gwangju 61453, South Korea E-mail: chosi@chosun.ac.kr

Fax: +82-62-225-2702

Radiological dimensions of the Eustachian tube in patients with adhesive otitis media

S Alanazy^{1,2}, H Kim¹, G-S Nam¹, H C Kim³ and S I Cho¹

Departments of ¹Otolaryngology – Head and Neck Surgery, and, ³Radiology, Chosun University College of Medicine, Gwangju, South Korea and ²Department of Surgery, Unaizah College of Medicine and Medical Sciences, Qassim University, Buraydah, Saudi Arabia

Abstract

Objective. This study aimed to analyse the computed tomography parameters for effective ventilation in patients with adhesive otitis media.

Methods. Twenty-six patients with unilateral adhesive otitis media were included in the study. The patients' temporal bone computed tomography images were retrospectively reviewed. Eustachian tube length and diameter were measured. Mastoid pneumatisation and middleear size were evaluated by measuring petroclival and Eustachian tube-tympanic cavity ventilation angles.

Results. The average Eustachian tube length was 38.4 mm and 38.9 mm in adhesive otitis media and healthy ears, respectively. The Eustachian tube diameter of the adhesive otitis media ears (1.47 mm) was significantly narrower than that of the healthy ears (1.83 mm). There were no significant differences in the angles between adhesive otitis media and healthy ears.

Conclusion. A narrow Eustachian tube diameter was associated with developing adhesive otitis media. Measuring Eustachian tube diameter is simple and can be routinely performed when examining temporal bone computed tomography images for Eustachian tube function evaluation.

Introduction

Adhesive otitis media is adhesion of the tympanic membrane to the cochlear promontory and/or ossicles. It occurs as a sequela of long-standing inadequate ventilation of the middle ear, ¹ The functions of the Eustachian tube include ventilation of the middle ear, drainage of secretions and protection against pathological micro-organisms.² Inadequate ventilation of the middle ear results from abnormal function of the Eustachian tube.³ Chronic dysfunction of the Eustachian tube leads to progressive adhesion of the tympanic membrane to the medial wall of the middle-ear cavity and ossicular chains, resulting in fibrosis and progression to adhesive otitis media.⁴

Adhesive otitis media accounts for 3–5 per cent of all chronic otitis media cases.⁵ Irreversible adhesion and fibrosis of the middle ear in adhesive otitis media results in significant hearing loss, tinnitus, ear fullness and otorrhoea.^{1,6} The diagnosis of adhesive otitis media is established during otomicroscopic examination by permanent tympanic membrane retraction and adhesion to the medial wall of the middle-ear cavity, confirmed with the Valsalva manoeuvre.⁷ Audiological assessment also helps in establishing the diagnosis.⁶

Several factors contribute to the pathogenesis of adhesive otitis media, including dysfunction of the Eustachian tube, degree of mastoid pneumatisation, variations of the compartments and folds in the middle ear, variations in craniofacial development, and middle-ear cavity size.⁸⁻¹⁰ Eustachian tube dysfunction is the most critical cause in the pathogenesis of adhesive otitis media, leading to negative pressure in the tympanic cavity, and resulting in the invagination and adhesion of the tympanic membrane to the medial wall of the middle-ear cavity.^{11,12} Variations in petrous bone angles, including the petroclival and Eustachian tube–tympanic cavity ventilation angles, can indicate relatively less pneumatisation of the mastoid and small middle-ear cavity, which portends greater susceptibility to the adhesion process.⁸

An effective treatment, balloon Eustachian tuboplasty, was recently introduced to treat patients with obstructive Eustachian tube dysfunction.¹³ Balloon Eustachian tuboplasty can be performed to improve Eustachian tube function in patients with adhesive otitis media. However, there have been no defined parameters for Eustachian tube dysfunction and ventilation for planning appropriate surgical techniques. This study aimed to investigate the parameters for adequate ventilation through the Eustachian tube in adhesive otitis media ears on computed tomography (CT).

Methods

Patients

© The Author(s), 2022. Published by Cambridge University Press on behalf of J.L.O. (1984) LIMITED

This study included 26 patients with a mean (\pm standard deviation (SD)) age of 47.2 \pm 17.3 years, who were diagnosed with unilateral adhesive otitis media at hospital between

January 2016 and December 2020. Their healthy side was used as the control. Adhesive otitis media was diagnosed when one or more tympanic membrane quadrants adhered to the cochlear promontory and/or ossicles. The diagnosis was established based on otomicroscopy, audiometry and temporal bone CT findings. Patients with craniofacial anomalies, temporal bone trauma history or tympanic membrane perforation were excluded. The institutional review board at the hospital approved the study (approval number: 2021-08-024), and informed consent was exempted.

Computed tomography scan

All patients underwent multi-detector CT scanning to evaluate further the anatomical nature of the temporal bone and the extent of the disease. The CT imaging was performed with Toshiba Aquilion One scanner (Canon Medical Systems, Tochigi, Japan) with the following settings: 135 kVp tube voltage, 300 mA tube current, 22 mm field of view, 4000 HU window width, 1000 HU window level, 0.5 mm slice thickness and 0.25 mm slice interval.

Measurements

The radiological measurements were performed retrospectively. The Eustachian tube length was measured as a straight line between the tympanic and pharyngeal orifices of the Eustachian tube on axial CT. The tympanic orifice was identified at the cochlear basal turn level, and then the point of measurement was adjusted to be at the centre of the tympanic orifice. The pharyngeal orifice was identified lateral to the torus tubarius, and the orifice was adjusted to be at the level of the torus tubarius tip. After that, the axial CT section was moved until both points of measurement (tympanic and pharyngeal orifices) appeared in the same section; the length was measured in millimetres (Figure 1).^{14,15} The connection of fibrocartilaginous and osseous portions of the Eustachian tube on the axial CT section was identified. The most irregular and narrowest part of the Eustachian tube was considered the diameter, measured in millimetres (Figure 2).¹⁶

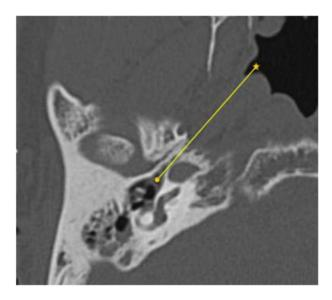

Fig. 1. Eustachian tube length was measured as a straight line between the tympanic and pharyngeal orifices of the Eustachian tube on an axial computed tomography scan (\bullet = tympanic orifice, \star = pharyngeal orifice).

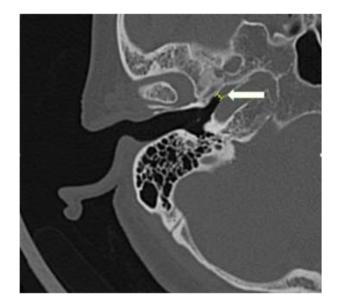

Fig. 2. An Yellow line (arrow) on an axial computed tomography scan shows the narrowest section of the bony portion of the Eustachian tube.

In order to assess mastoid pneumatisation and middle-ear formation by the Eustachian tube function, the petroclival and Eustachian tube-tympanic cavity ventilation angles were measured. The petroclival angle was described as the angle between the midsagittal line passing through the sphenoid crest and protuberantia occipitalis interna and the other line starting from the midclivus and passing through the posterior surface of the petrous bone at the internal auditory canal level that appeared widest (Figure 3). The Eustachian tube-tympanic cavity ventilation angle was defined as the angle between

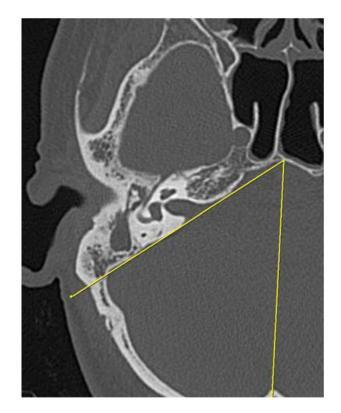

Fig. 3. The petroclival angle was measured on an axial computed tomography scan between the midsagittal line (a line on the sphenoid crest through nasal septal bone and protuberantia occipitalis interna) and the other line passing into the posterior surface of the petrous bone at the level of the internal auditory canal.

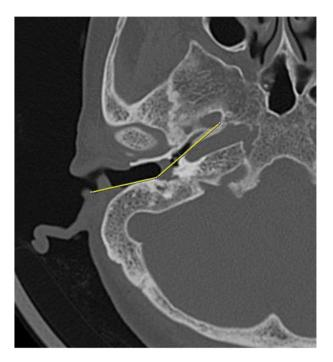

Fig. 4. The Eustachian tube-tympanic cavity ventilation angle was measured on an axial computed tomography scan. The angle was defined between a line through the posterior lip of the tympanic orifice of the Eustachian tube and the other line to the posterior bony wall of the external auditory canal.

a longitudinal axis through the Eustachian tube–tympanic orifice and the tangential line to the external auditory canal posterior bony wall (Figure 4).⁸

The measurements were carried out bilaterally in both adhesive otitis media and healthy ears by one radiologist and one otologist, and the results were compared between adhesive otitis media and healthy ears.

Statistical analysis

The data were analysed with Stata statistical software, version 17 (StataCorp, College Station, Texas, USA), and presented as numbers (percentages) for categorical variables, and as means $(\pm SDs)$ for continuous variables. Comparison between continuous variables was performed using independent *t*-tests. A *p*-value of less than 0.05 was considered statistically significant.

Results

Of the 26 patients diagnosed with unilateral adhesive otitis media, 13 (50 per cent) were male and 13 (50 per cent) were female. The mean age was 47.2 ± 17.3 years (range, 9–72 years). The unilateral adhesive otitis media was right- and left-sided in 15 (57.69 per cent) and 11 (42.31 per cent) patients, respectively.

The Eustachian tube length in adhesive otitis media and healthy ears was 38.4 ± 2.5 mm and 38.9 ± 3.1 mm, respectively. The difference between the two groups was not statistically significant (p = 0.528). The diameter of the Eustachian tube in adhesive otitis media and healthy ears was 1.47 ± 0.44 mm and 1.83 ± 0.58 mm, respectively. The diameter of the Eustachian tube in adhesive otitis media ears was significantly narrower than in healthy ears (p = 0.018) (Table 1).

The petroclival angle in adhesive otitis media and healthy ears was $57.26 \pm 4.55^{\circ}$ and $58.65 \pm 4.51^{\circ}$, respectively. The Eustachian tube–tympanic cavity ventilation angle was $148.39 \pm 6.99^{\circ}$ in adhesive otitis media ears and $151.95 \pm 8.09^{\circ}$ in healthy ears.

Table 1. CT parameters for Eustachian tube ventilation*

Parameter	Adhesive otitis media ears (mean (SD))	Healthy ears (mean (SD))	<i>P</i> -value
ET length (mm)	38.4 (2.5)	38.9 (3.1)	0.528
ET diameter (mm)	1.47 (0.44)	1.83 (0.58)	0.018^{\dagger}
Petroclival angle (°)	57.26 (4.55)	58.65 (4.51)	0.272
ET-tympanic cavity angle (°)	148.39 (6.99)	151.95 (8.09)	0.096

*Comparison between adhesive otitis media ears and healthy ears. [†]Indicates significant difference (p < 0.05). CT = computed tomography; SD = standard deviation; ET = Eustachian tube

There was no statistical difference in the petroclival angle (p = 0.272) or the Eustachian tube–tympanic cavity ventilation angle (p = 0.096) between adhesive otitis media and healthy ears.

Discussion

Various craniofacial measurements have been studied in relation to otitis media. In a cadaver study, a short Eustachian tube, interaural length, and distance between the midsella and staphylion were associated with otitis media.¹⁷ Another study using lateral cephalography reported that the bony Eustachian tube, the vertical portion of the tensor veli palatini muscle, and the mastoid air cell system were smaller in secretory otitis media cases than in controls.¹⁸ Additionally, the length of the anterior skull base, the angle between the anterior and medial skull base, upper facial height, and maxillary depth on lateral cephalography have been reported as predictive factors for otitis media.¹⁹

The length and angle of the Eustachian tube can be precisely measured using CT. A straight measurement between the tympanic and pharyngeal orifices is an appropriate and straightforward method to assess Eustachian tube length. The length of the Eustachian tube is 37.0 ± 4.16 mm in adults, while the Eustachian tube angle is 45° and 10° in adults and infants, respectively.^{20,21} We investigated a straight line between the tympanic and pharyngeal orifices to measure the length of the Eustachian tube. The average length in adhesive otitis media and healthy ears was 38.4 mm and 38.9 mm, respectively. There was no difference in Eustachian tube length between adhesive otitis media and healthy ears. This finding is consistent with that of Dinç et al.,²¹ who reported no difference in Eustachian tube length between the chronic otitis media and healthy sides. In addition, Takasaki et al.²² reported Eustachian tube length and angle using multiplanar reconstruction CT in children with and without secretory otitis media. No difference was found in the length and angle of the Eustachian tube, suggesting that a short and horizontal Eustachian tube might not be a main aetiological factor for developing otitis media in children.

In our study, the CT axial section was used to measure the Eustachian tube diameter to find any contribution in patients with unilateral adhesive otitis media. This measurement is relatively simple, easy and non-time-consuming, and can be performed routinely on a temporal bone CT scan. The diameter of the Eustachian tube was narrower in adhesive otitis media ears than in healthy ears, indicating a positive correlation between Eustachian tube diameter and adhesive otitis media development. Despite different ear pathology, this result is consistent with a

study by Paltura *et al.*, where they found a smaller bony Eustachian tube diameter in chronic otitis media patients.¹⁶ Shim *et al.*²³ reported that a larger cross-sectional area of the Eustachian tube on pre-operative coronal CT was associated with better post-operative results. According to the results of this study, the diameter of the Eustachian tube can be used to choose the appropriate surgical technique with or without Eustachian tube dilatation, and to predict the surgical outcomes.

Balloon Eustachian tuboplasty is a novel treatment procedure for Eustachian tube dilatory dysfunction. Balloon Eustachian tuboplasty treatment improved Eustachian tube ventilation in patients with mild to moderate atelectasis (Sadé grade I and II).¹³ Eustachian tube score was improved in patients with adhesive otitis media who underwent balloon Eustachian tuboplasty with cartilage tympanoplasty, compared with those undergoing cartilage tympanoplasty alone.⁶ Balloon Eustachian tuboplasty treatment also reduced tympanic membrane retraction in children with chronic otitis media with effusion.²⁴

The petroclival and Eustachian tube–tympanic cavity ventilation angles have been reported to be more acute in adhesive otitis media.⁸ However, we did not find any difference between the adhesive otitis media and healthy ears. We investigated the angles using the healthy side in the unilateral adhesive otitis media patients as the control, while the other study investigated different healthy participants as the controls. This difference in the study participants may have contributed to the differences in the results. However, Sirikci *et al.*²⁵ examined the Eustachian tube angle in chronic otitis media cases, and did not find any difference in the angles between disease and control groups.

- Eustachian tube diameter in adhesive otitis media ears was significantly narrower than in healthy ears
- · Measuring Eustachian tube diameter is simple
- This measurement can be routinely performed when examining temporal bone computed tomography scans for Eustachian tube function evaluation
- Eustachian tube diameter measurement can be used to plan appropriate surgical techniques

Dynamic imaging and cine techniques of the Eustachian tube using four-dimensional CT have been reported to evaluate the dynamic changes between the open and closed states of the Eustachian tube.^{26,27} We investigated the parameters of conventional CT imaging, which offers no insight into dynamic changes of the Eustachian tube. Further studies are necessary to evaluate the dynamic function of the Eustachian tube in patients with adhesive otitis media.

Conclusion

The diameter of the Eustachian tube was significantly narrower in the adhesive otitis media ears and was associated with developing adhesive otitis media. Measuring Eustachian tube diameter can be routinely performed, and used to plan appropriate surgical techniques and predict outcomes.

Acknowledgement. This study was financially supported by research funding from Chosun University, Gwangju, South Korea (2022).

Competing interests. None declared

References

1 Doğru H, Tüz M, Uygur K, Candir O, Yariktaş M. Tympanostomy preceding tympanoplasty: could it be a new approach for the management of adhesive otitis media. J Otolaryngol 2003;32:411–14

- 2 Sudhoff HH, Mueller S. Treatment of pharyngotympanic tube dysfunction. *Auris Nasus Larynx* 2018;**45**:207–14
- 3 Djalilian HR, Paparella MM. The atelectatic ear. Curr Opin Otolaryngol Head Neck Surg 2000;8:369-74
- 4 Sadé J. The buffering effect of middle ear negative pressure by retraction of the pars tensa. *Am J Otol* 2000;**21**:20–3
- 5 Dommerby H, Tos M. Sensorineural hearing loss in chronic adhesive otitis. Arch Otolaryngol Head Neck Surg 1986;112:628–34
- 6 Si Y, Chen Y, Xu G, Chen X, He W, Zhang Z. Cartilage tympanoplasty combined with eustachian tube balloon dilatation in the treatment of adhesive otitis media. *Laryngoscope* 2019;**129**:1462–7
- 7 Larem A, Haidar H, Alsaadi A, Abdulkarim H, Abdulraheem M, Sheta S *et al.* Tympanoplasty in adhesive otitis media: a descriptive study. *Laryngoscope* 2016;**126**:2804–10
- 8 Satar B, Hidir Y, Coskun U. New morphometric findings in adhesive otitis media: petroclival angle and eustachian tube-tympanic cavity ventilation angle. *Auris Nasus Larynx* 2010;37:61–5
- 9 Palva T, Ramsay H. Chronic inflammatory ear disease and cholesteatoma: creation of auxiliary attic aeration pathways by microdissection. *Am J Otol* 1999;20:145–51
- 10 Ruah CB, Schachern PA, Paparella MM, Zelterman D. Mechanisms of retraction pocket formation in the pediatric tympanic membrane. Arch Otolaryngol Head Neck Surg 1992;118:1298–305
- 11 Tos M. Experimental tubal obstruction. Changes in middle ear mucosa elucidated by quantitative histology. *Acta Otolaryngol* 1981;**92**:51–61
- 12 Sadé J, Berco E. Atelectasis and secretory otitis media. Ann Otol Rhinol Laryngol 1976;85:66-72
- 13 Plaza G, Navarro JJ, Alfaro J, Sandoval M, Marco J. Consensus on treatment of obstructive Eustachian tube dysfunction with balloon Eustachian tuboplasty. Acta Otorrinolaringol Esp (Engl Ed) 2020;71:181–9
- 14 Janzen-Senn I, Schuon RA, Tavassol F, Lenarz T, Paasche G. Dimensions and position of the Eustachian tube in humans. *PLoS One* 2020;15: e0232655
- 15 Falkenberg-Jensen B, Hopp E, Jablonski GE, Pripp AH, Silvola JT. The cartilaginous Eustachian tube: reliable CT measurement and impact of the length. Am J Otolaryngol 2018;39:436–40
- 16 Paltura C, Can TS, Yilmaz BK, Dinç ME, Develioğlu ÖN, Külekçi M. Eustachian tube diameter: is it associated with chronic otitis media development? Am J Otolaryngol 2017;38:414–16
- 17 Todd NW. Cranial anatomy and otitis media: a cadaver study. *Am J Otol* 1998;**19**:558–64
- 18 Kemaloğlu YK, Göksu N, Ozbilen S, Akyildiz N. Otitis media with effusion and craniofacial analysis-II: "mastoid-middle ear-eustachian tube system" in children with secretory otitis media. *Int J Pediatr Otorhinolaryngol* 1995;**32**:69–76
- 19 Di Francesco RC, Sampaio PL, Bento RF. Correlation between otitis media and craniofacial morphology in adults. *Ear Nose Throat J* 2007;86:738–43
- 20 Ishijima K, Sando I, Balaban C, Suzuki C, Takasaki K. Length of the Eustachian tube and its postnatal development: computer-aided threedimensional reconstruction and measurement study. Ann Otol Rhinol Laryngol 2000;109:542–8
- 21 Dinç AE, Damar M, Uğur MB, Öz II, Eliçora SŞ, Bişkin S et al. Do the angle and length of the Eustachian tube influence the development of chronic otitis media? *Laryngoscope* 2015;**125**:2187–92
- 22 Takasaki K, Takahashi H, Miyamoto I, Yoshida H, Yamamoto-Fukuda T, Enatsu K *et al.* Measurement of angle and length of the Eustachian tube on computed tomography using the multiplanar reconstruction technique. *Laryngoscope* 2007;**117**:1251–4
- 23 Shim HJ, Choi AY, Yoon SW, Kwon KH, Yeo SG. The value of measuring Eustachian tube aeration on temporal bone CT in patients with chronic otitis media. *Clin Exp Otorhinolaryngol* 2010;3:59–64
- 24 Tisch M, Maier S, Preyer S, Kourtidis S, Lehnerdt G, Winterhoff S et al. Balloon Eustachian tuboplasty (BET) in children: a retrospective multicenter analysis. Otol Neurotol 2020;41:e921–33
- 25 Sirikci A, Bayazit YA, Bayram M, Kanlikama M. Significance of the auditory tube angle and mastoid size in chronic ear disease. Surg Radiol Anat 2001;23:91–5
- 26 Jufas N, Deveau N, Bance M. Dynamic cine imaging of the Eustachian tube using four-dimensional computed tomography. J Laryngol Otol 2016;130:1162–4
- 27 Smith ME, Scoffings DJ, Tysome JR. Imaging of the Eustachian tube and its function: a systematic review. *Neuroradiology* 2016;58:543–56