cambridge.org/cty

Brief Report

Cite this article: Atkins CA, Cashen K, Jackson K, Beckerman Z, and Sherwin JI (2024) Pulmonary embolism from right ventricular myxoma in a child with undiagnosed Carney complex. *Cardiology in the Young* **34**: 1363–1365. doi: 10.1017/S1047951124000684

Received: 21 November 2023 Revised: 25 January 2024 Accepted: 3 March 2024 First published online: 12 April 2024

Keywords:

pulmonary embolism; cardiac myxoma; carney complex; child

Corresponding author:

Christopher Atkins; Email: Christopher.atkins@duke.edu

© The Author(s), 2024. Published by Cambridge University Press. This is an Open Access article, distributed under the terms of the Creative Commons Attribution licence (http://creativeco mmons.org/licenses/by/4.0/), which permits unrestricted re-use, distribution and reproduction, provided the original article is properly cited.



Pulmonary embolism from right ventricular myxoma in a child with undiagnosed Carney complex

Christopher A. Atkins¹, Katherine Cashen², Kimberly Jackson², Ziv Beckerman³ and Jennifer I. Sherwin²

¹Division of Pediatric Cardiology, Duke University Hospital, Durham, NC, USA; ²Division of Pediatric Critical Care Medicine, Department of Pediatrics, Duke University Hospital, Durham, NC, USA and ³Division of Cardiovascular and Thoracic Surgery, Department of Surgery, Duke University Hospital, Durham, NC, USA

Abstract

Pediatric pulmonary embolism occurs in 8.6–57 per 100,000 hospitalised children. We report a novel case of bilateral pulmonary emboli in a child presenting with dyspnoea who was found to have large right ventricular myxoma and subsequent diagnosis of Carney complex. After resection of the right ventricular myxoma and bilateral pulmonary embolectomy, she had a full recovery and an excellent outcome.

Carney complex is a rare multiple neoplasia and lentiginosis syndrome hallmarked by multiple endocrine and non-endocrine tumours, abnormal skin pigmentation, myxomas (heart, breast, bone, skin, and mucosae), melanotic schwannoma, and a predisposition to various cancers, especially in the thyroid, ovaries, pancreas, and liver.^{1,2} Cardiac myxomas occur most commonly in one of the atria (75% in left atrium, 19% in the right atrium) and rarely in the right or left ventricle.³ With right ventricular myxomas, patients are monitored for inflow and/or outflow obstruction and potential thromboembolic events (pulmonary arterial or systemic embolic events, if there is a concomitant atrial septal defect or patent foramen ovale).⁴ While embolism occurs in 30 to 40 percent of patients with myxomas, evidence of clinically significant embolic events from right-sided tumours is uncommon.⁵

Case

A 14-year-old female presented to the hospital after two days of shortness of breath and pleuritic chest pain. Her oxygen saturation was normal, but she was tachycardic for her age. An elevated D-dimer of 8,000 ug/L prompted chest CT, which showed large bilateral pulmonary emboli (Image 1). Echocardiogram demonstrated a large mass $(3\times3\times7 \text{ cm})$ in the right ventricle

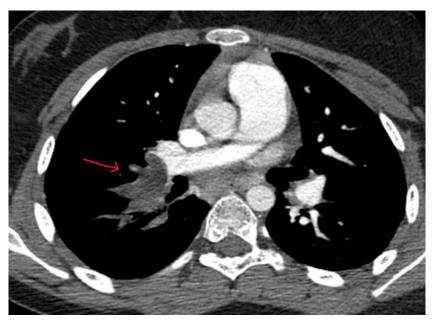

Figure 1. CT scan at the level of the right ventricular outflow tract showing a pulmonary embolus of the distal right pulmonary artery (red arrow).

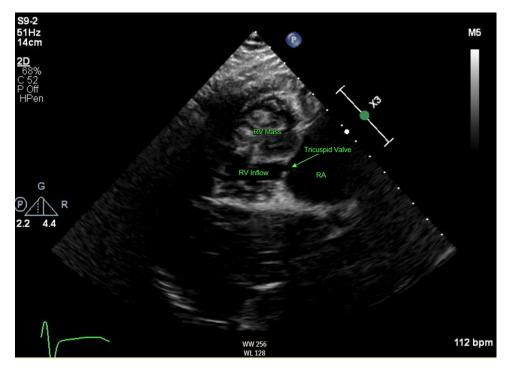

Figure 2. Echocardiogram 2-dimensional image/ clip in a parasternal long axis view tilted towards the tricuspid valve and right ventricle (RV) inflow. There is a large mobile right ventricular pedunculated mass measuring $3 \times 3 \times 7$ cm from the RV free wall originating beneath the tricuspid valve annulus and extending to the outflow tract and abutting a portion of the pulmonary valve.

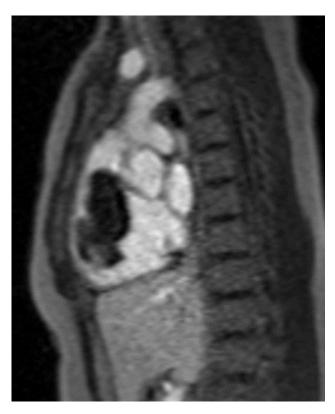

Figure 3. MRI image in right ventricle (RV) inflow/outflow view showing a mobile, heterogeneous cardiac mass connecting to a stalk arising from mid body of RV cavity measuring $6.2 \times 2.9 \times 3.2$ cm.

extending through right ventricular outflow tract, right ventricular dilation, and normal right ventricle function (Image/Video 2). Additional laboratory results showed a normal white blood cell count, haemoglobin, and platelet count. Inflammatory markers

were elevated with a C-Reactive protein of 10 mg/dL and fibrinogen of 810 mg/dL. Systemic heparin was started, and she was transferred to our paediatric cardiac ICU.

On physical examination, she had multiple abnormal cutaneous and mucosal lentigines. Further review of past medical history reveled that she had a pituitary adenoma resected 3 years prior. She was conceived by donor egg thus maternal family history was unknown and paternal family history was unrevealing.

Cardiac MRI was obtained the day after presentation to further characterise the type and location of the mass and showed a large, mobile right ventricle mass with attachment to the mid-cavity wall/ tricuspid support apparatus and a mass in the right pulmonary artery bifurcation with extension to the left pulmonary artery (Image 3). Imaging characteristics on MRI, including + SSFP, +T1, +T2, - fat saturation, - first-pass perfusion, - late gadolinium, were consistent with a myxoma. She was taken to the operating room the following day for right ventricular myxoma resection and bilateral pulmonary embolectomy (Image 4). Pathology was able to confirm the mass as a cardiac myxoma and thromboembolized cardiac myxoma into the pulmonary arteries. She did well postoperatively and was discharged home on hospital day 4 with the new diagnosis of Carney complex (multiple endocrine neoplasia, lentiginosis syndrome, cardiac myxomas, and endocrine/non-endocrine tumours). Genetic testing was sent for PRKAR1A gene sequencing and deletion/duplication studies that returned for an intronic variant of unknown significance (c.502 + 3A > C) consistent with a pathogenic variant. She continues to do well and is followed closely by paediatric endocrinology, genetics, and cardiology.

Discussion

Primary cardiac tumours are rare and range from 0.017% to 0.19% based on autopsy studies with a combined frequency of 0.02%.⁶ Cardiac myxomas have an incidence of 0.5–1 per million per year. Unlike cardiac tumours with high rates of recurrence, cardiac myxomas may appear in younger children.⁷ In patients with

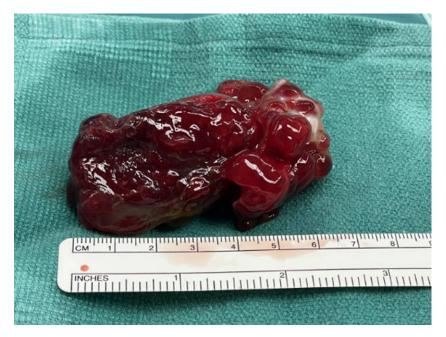

Figure 4. $6.2 \times 4.8 \times 2.4$ cm dark-brown, haemorrhagic, myxoid soft tissue mass with resection margin removed during right ventricular myxoma resection and bilateral pulmonary embolectomy. Sectioning demonstrates a markedly myxoid cut surface with 90% haemorrhage.

Carney complex, cardiac myxomas occur at a much higher incidence than in the general population and can be found in up to 20–40% of cases.⁸ In a recent cohort of patients with Carney complex and cardiac myxoma, there was a recurrence rate of 44%, which is much higher than prior estimates of 10 to 22%.³ Thus, children with Carney complex and history of excised cardiac myxoma should be followed with biannual echocardiograms for 20 years, then by yearly echocardiograms through adulthood.² Most cases of Carney complex are caused by a pathogenic mutation in the PPKAR1A gene on chromosome 17q24 as was demonstrated in our patient.⁷

Conclusion

Paediatric pulmonary embolism due to cardiac myxoma is rare with most cardiac myxomas occurring in the atria. To our knowledge, this is the first paediatric case of Carney syndrome presenting with bilateral pulmonary embolism. A high index of suspicion, careful examination, and early diagnostic imaging resulted in a clear diagnosis and an excellent outcome.

Supplementary material. The supplementary material for this article can be found at https://doi.org/10.1017/S1047951124000684.

Financial support. This research received no specific grant from any funding agency, commercial, or not-for-profit sectors.

Competing interests. None.

References

- 1. Zaidi AU, Hutchins KK, Rajpurkar M. Pulmonary embolism in children. Front Pediatr 2017; 5: 170.
- Pitsava G, Zhu C, Sundaram R, Mills JL, Stratakis CA. Predicting the risk of cardiac myxoma in Carney complex. Genet Med 2021; 23: 80–85.
- Burke A, Virmani R. Tumors of the heart and great vessels. Armed Forces Institute of Pathology, Washington, DC, 1996.
- Ma G, Wang D, He Y, Zhang R, Zhou Y, Ying K. Pulmonary embolism as the initial manifestation of right atrial myxoma: a case report and review of the literature. Medicine 2019; 98: e18386.
- 5. Reynen K. Cardiac myxomas. 1995; 333:1610-1617.
- Reynen K. Frequency of primary tumors of the heart (brief report). AM J Cardiol 1996; 77: 107.
- Sarjeant JM, Butany J, Cusimano RJ. Cancer of the heart: epidemiology and management of primary tumors and metastases. AM J Cardiovasc Drugs 2003; 3: 407–421.
- 8. Espiard S, Bertherat J. Carney complex. Front Horm Res 2013; 41: 50-62.