TO THE EDITOR

IL6-Gene Variation in Parkinson's Disease

I have read with interest the recent report on the putative impact of chemokine polymorphisms in Parkinson's Disease¹. Based on a meta-analysis of case-control investigations for IL-6 and several other candidate genes, the authors concluded protective effects of an IL-6 promoter variant, rs1800795 or IL-6 G[-174]C. However, key issues appear to have been overlooked. Firstly, the study by Infante et al² used a TaqMan genotyping procedure with unknown primers. It is therefore impossible to tell in retrospect whether the transcribed or the antiparallel DNA strand served for allele calling and whether the risk allele was "G", or "C". As rs1800795 stands for a canonical substitution that can be read as "G" or as "C" depending on the template, strand information is essential to define genetic exposure. A second study³ used sequence-specific oligo probes that do not differentiate between "G" and "C" but rather call only the "C" allele on the transcribed strand. A third study⁴ genotyped the non-transcribed strand as can be verified by consulting the original pyrosequencing protocol. Chu et al failed to correct for the alternate strand and have mistaken "G" for "C". In other words, two of the three studies in question are non-informative and the third gives results that were misinterpreted. Finally, the authors have muddled IL-6 studies in Table 2 and have omitted additional studies⁵.

The confusion of risk and protective alleles emphasizes further the need for strand-sensitive meta-analyses of G:C and A:T transversions. It is unfortunate that this procedure is not routinely implemented in PDGene (URL: http://www.pdgene. org), a database that was consulted by the authors and that also offers meta-analyses of case-control investigations. Having reviewed all PDGene entries for rs1800795, I note that as of September 2012, data from multiple studies²⁻⁴ have been misassigned to rs13447446, a G:T substitution 63bp downstream from rs1800795. Other studies that did not investigate rs1800795 are included in PDGene's meta-analysis of this variant. While Chu et al must be given credit for identifying these errors, the information available is insufficient to support a protective role of rs1800795 in Parkinson's disease.

Philipp G. Sand Department of Psychiatry, University of Regensburg, Regensburg, Germany Email: philipp.sand@ukr.de

REFERENCES

- Chu K, Zhou X, Luo BY. Cytokine gene polymorphisms and Parkinson's disease: a meta-analysis. Can J Neurol Sci. 2012; 39(1):58-64.
- Infante J, García-Gorostiaga I, Sánchez-Juan P, et al. Inflammationrelated genes and the risk of Parkinson's disease: a multilocus approach. Eur J Neurol. 2008;15(4):431-3.
- Ross OA, O'Neill C, Rea IM, et al. Functional promoter region polymorphism of the proinflammatory chemokine IL-8 gene associates with Parkinson's disease in the Irish. Hum Immunol. 2004;65(4):340-6.
- Håkansson A, Westberg L, Nilsson S, et al. Interaction of polymorphisms in the genes encoding interleukin-6 and estrogen receptor beta on the susceptibility to Parkinson's disease. Am J Med Genet B Neuropsychiatr Genet. 2005;133B(1):88-92.
- Maraganore DM, de Andrade M, Lesnick TG, et al. High-resolution whole-genome association study of Parkinson disease. Am J Hum Genet. 2005;77(5):685-93.

TO THE EDITOR

A Case of Collet–Sicard Syndrome Caused by Necrotizing Otitis Externa

Collet–Sicard syndrome (CSS), palsy of cranial nerves nine, ten, eleven, and twelve, can be caused by a diverse set of disorders. Collet–Sicard syndrome is distinguished from Villaret syndrome by the lack of sympathetic nerve fibre involvement. The most common cause of CSS is otologic tumour¹. Other causes include non-otologic neoplasia (primary or secondary): parotid tumours, skull base tumours, prostate metastases, kidney metastases, breast metastases, and melanoma metastases. Multiple myeloma and schwannomas of the hypoglossal nerve, and Hodgkin's disease have been reported as causes. Vascular lesions including carotid aneurysms and jugular vein phlebitis can cause CSS. Other rare causes of CSS have been reported¹.

Herewith, we report a patient with Collet–Sicard syndrome resulting from malignant otitis externa (OE) and subsequent abscess formation. To the best of our knowledge, this is only the second reported case of infectious CSS.

CASE REPORT

A 67-year-old man presented with a three week history of progressive dysphagia to solids and liquids accompanied by episodic regurgitation and emesis of partially digested food. His past history was significant for type 2 diabetes mellitus, hypertension, erectile dysfunction, obesity, osteoarthritis, and hypothyroidism. He had been diagnosed with left sensorineural hearing loss and left OE five months prior. Ear culture was positive for *Pseudomonas aeruginosa*. Despite an aggressive antibiotic regimen and frequent debridement and microcleaning, the OE had persisted.

A swallowing assessment prior to neurologic consultation suggested severely impaired oral and pharyngeal phases of swallowing with a high risk of aspiration on all textures. This necessitated a G-tube placement. The patient was admitted to hospital. Examination by a neurologist showed a deviated tongue to the left, failure of the left soft palate to rise, severe left sternocleidomastoid (SCM) and upper trapezius weakness and atrophy, and mild dysarthria. The initial differential diagnosis included bulbar-onset amyotrophic lateral sclerosis (ALS). Subsequent examination 3.5 months later revealed persistent

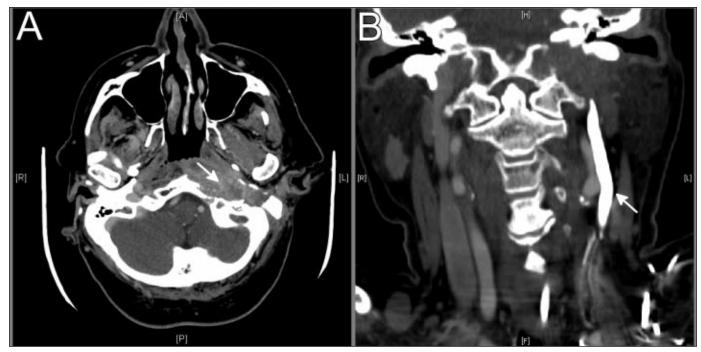

Figure: CT head with contrast taken shortly after the onset of cranial nerve IX, X, XI, and XII palsy. A) Contrast-enhanced axial CT shows illmarginated soft tissue (arrow) in the left carotid space that completely surrounds the distal cervical internal artery. B) Contrast-enhanced coronal CT shows erosion of the left clivus and temporal styloid process with deep venous sinus thrombosis (arrow).

dysarthria, dysphagia, tongue deviation to left with mild atrophy, and significant atrophy and weakness of the left SCM and upper trapezius. Infrequent fasiculations were noted in the left hemitongue and left trapezius.

Magnetic resonance imaging suggested a left nasopharyngeal carotid space mass with osseous involvement of the left clivus. This mass impinged on cranial nerves IX, X, XI, and XII exiting the brainstem. Contrast computed tomogram (CT) of the neck revealed bony erosion of the left skull base including the left side of the clivus, bony walls of the foramen lacerum, the jugular foramen, and the inferomedial portion of the petrous temporal bone adjacent to the petrooccipital fissure. Additionally, there was a venous sinus thrombosis in the left transverse and sigmoid sinuses (Figure).

The patient was treated with heparin for the venous thrombosis. He subsequently developed a lower gastrointestinal bleed that necessitated discontinuation of anticoagulation. The infection was treated with intravenous meropenem and oral ciprofloxacin for four months. His symptoms gradually improved. Follow-up CT scans, two months after the initial presentation, showed a persistent skull-base mass, an unchanged venous sinus thrombosis, and slight improvement to the left mastoid air cells.

Four months after presentation, the patient's deficits had partially, but not fully, resolved. He was back on a normal diet and had had his G-tube removed. There was less weakness of the SCM, trapezius, and swallowing musculature. Further nerve conduction studies were performed. The left spinal accessory nerve compound motor action potential was 0.7 mV compared

with the right side at 2.3 mV. There was denervation with chronically-remodelled polyphasic motor unit potentials in the left SCM and trapezius muscles.

DISCUSSION

Cranial nerves IX, X, and XI all pass through the jugular foramen. The jugular foramen pars nervosa contains the glossopharyngeal nerve and the jugular foramen pars vascularis contains the vagus and spinal accessory nerves. Cranial nerve twelve passes through the hypoglossal canal, and exits near the jugular foramen. An inflammatory process located in the posterior lacerocondylar space can cause CSS¹.

This patient developed otitis externa (OE) likely as a result of his poorly-controlled type 2 diabetes mellitus. This OE was subsequently complicated by skull-base abscess, which caused CSS. *Pseudomonas aeruginosa* is a common cause of OE in diabetic patients. Despite local and systemic antibiotic therapy for the OE, the infection spread from the mastoid air cells to the skull base whence it caused cranial nerve palsies. In this patient's case, it is unlikely that the venous sinus thrombosis caused the cranial nerve palsies. The palsies improved when the infection was resolved despite the thrombosis remaining. There have been several reports of CSS caused by venous thrombosis¹. In all of these cases, the thrombosis was in the jugular vein; in this patient's case, the thrombosis was in the transverse and sigmoid sinuses.

In a review of the literature, we found one case report in which there was an infectious cause of CSS². A 56-year-old man

with a history of type 2 diabetes mellitus and prior cerebrovascular accident (CVA) developed skull-based osteomyelitis and subsequent CSS plus unilateral facial nerve palsy. In his case, the presenting symptoms included dysphagia to solids and liquids, hoarseness, facial palsy, and neck pain. These symptoms were mistaken for a CVA. Eventually, oseomyelitis was recognized, he underwent surgical debridement, and he had a course of intravenous antibiotics. His condition soon drastically improved.

There were several reports of syndromes similar to CSS caused by infection. In these cases, the syndromes involved palsies of some, but not all of cranial nerves IX, X, XI, and XII, with or without sympathetic nerve fibre involvement. Lee et al³ described a case of osteomyelitis causing cranial nerves IX, X, and XII palsy. An infectious cause of Villaret's syndrome was reported by Huang and Lu⁴ and by Goldstein et al⁵. The case reported by Goldstein et al⁵ is very similar to the case reported herewith. In that case, a 72-year-old man with prior history of type 2 diabetes mellitus and treatment-resistant OE presented with generalized weakness, confusion, otorrhea, otalgia, progressive hoarseness, and weight loss. He soon developed all of the signs of Villaret's syndrome. He responded well to aggressive surgical debridement.

We conclude that infection is a rare cause of Collet-Sicard syndrome. Skull-base infection should be on the differential diagnosis of a patient presenting with swallowing difficulties and focal cranial nerve palsies. Index-of-suspicion should be especially high when a chronic, treatment-resistant course of OE precedes the nerve palsies.

Seth A. Climans², Michel Melanson¹, Jamsheed A. Desai^{1,3}

Department of Medicine, Division of Neurology¹, Queen's University, Kingston General Hospital; School of Medicine², Queen's University, Kingston, Ontario; Department of Clinical Neurosciences, Hotchkiss Brain Institute³, University of Calgary, Calgary, Alberta, Canada Email: melansom@kgh.kari.net

REFERENCES

- Handley TPB, Miah MS, Majumdar S, Hussain SS. Collet-Sicard syndrome from thrombosis of the sigmoid-jugular complex: A case report and review of the literature. Int J Otolaryngol. 2010; 2010:1-5.
- Sibai TA, Ben-Galim PJ, Eicher SA, Reitman CA. Infectious Collet-Sicard syndrome in the differential diagnosis of cerebrovascular accident: a case of head-to-neck dissociation with skull-based osteomyelitis. Spine J. 2009;9(4):e6-e10.
- Lee, SJ, Young CW, Hee JC, et al. A case of atypical skull base osteomyelitis with septic pulmonary embolism. J Korean Med Sci. 2011;26(7):962.
- Huang K, Lu C. Skull base osteomyelitis presenting as Villaret's syndrome. Acta Neurol Taiwan. 2006;15(4):255.
- Goldstein R, Singh J, Israel Y, Sivaprasad L, Kobayashi M, Cortes J. Villaret's syndrome from skull base aspergillosis in a diabetic man: a case report. J Hosp Med. 2011;6(4):S185.