# **Research Article**



# The life and death of cremated infants and children from the Neo-Punic *tophet* at Zita, Tunisia

Jessica I. Cerezo-Román<sup>1,\*</sup>, Brett Kaufman<sup>2</sup>, Glenys McGowan<sup>3</sup>, Ali Drine<sup>4</sup>, Thomas R. Fenn<sup>1</sup>, Hans Barnard<sup>5</sup>, Rayed Khedher<sup>6</sup>, Sami Ben Tahar<sup>4</sup>, Stacy Edington<sup>7</sup>, Elyssa Jerray<sup>8</sup> & Megan Daniels<sup>9</sup>

- <sup>1</sup> Department of Anthropology, University of Oklahoma, Norman, USA
- <sup>2</sup> Department of the Classics, University of Illinois Urbana-Champaign, USA
- <sup>3</sup> School of Social Science, The University of Queensland, Saint Lucia, Australia
- <sup>4</sup> Institut National du Patrimoine Tunisie Archaeology, Tunis, Tunisia
- <sup>5</sup> Professor Emeritus, Cotsen Institute of Archaeology at UCLA, USA
- <sup>6</sup> Middle East and South Asia Studies, Wake Forest University, Winston-Salem, USA
- <sup>7</sup> Department of Anthropology, Baylor University, Waco, USA
- <sup>8</sup> Centre Camille Jullian, Aix-Marseille Universite, France
- <sup>9</sup> Department of Ancient Mediterranean and Near Eastern Studies, University of British Columbia, Vancouver, Canada
- \* Author for correspondence i jessica.cerezoroman@ou.edu

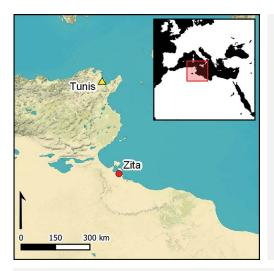

*Tophets* are Phoenician and Punic sanctuaries where cremated infants and children were buried. Many studies focus on the potentially sacrificial nature of these sites, but this article takes a different approach. Combining osteological analysis with a consideration of the archaeological and wider cultural context, the authors explore the short life-courses and mortuary treatments of 12 individuals in the *tophet* at the Neo-Punic site of Zita, Tunisia. While osteological evidence suggests life at Zita was hard, and systemic health problems may have contributed to the deaths of these individuals, their mortuary rites were attended to with care and without concrete indication of sacrifice.

Keywords: North Africa, bioarchaeology, life-course approach, palaeopathology, tophet, cremations

# Introduction

Intense debate shrouds the practice of infant sacrifice in Phoenician and Punic societies (see D'Andrea 2014 for a summary, see also Smith & Kahila 1992; Lee 1994; Bénichou-Safar

Received: 16 July 2022; Revised: 30 October 2023; Accepted: 5 December 2023

<sup>©</sup> The Author(s), 2024. Published by Cambridge University Press on behalf of Antiquity Publications Ltd. This is an Open Access article, distributed under the terms of the Creative Commons Attribution licence (https:// creativecommons.org/licenses/by/4.0/), which permits unrestricted re-use, distribution, and reproduction in any medium, provided the original work is properly cited.

2005; Smith *et al.* 2011; McCarty 2013; Xella *et al.* 2013; Mays 2014; Schwartz *et al.* 2017; Carroll 2018). Some scholars view the existence of *tophets*—Phoenician or Punic sanctuaries where infants and young children were cremated, placed in urns and ritually interred—as prima facie evidence for sacrifice; yet others urge caution in the interpretation of these sites, arguing that mortuary treatment may have differed depending on age and social identity (see online supplementary material (OSM) for detailed debate on infant sacrifice at some *tophets*). Classical texts and inscriptions can be highly informative for reconstructing Phoenician-Punic mortuary customs (Bénichou-Safar 2004). But variations in rituals between communities, which may not have been recorded in historical accounts (Vella 1996; Xella *et al.* 2013), and the inherent biases of such written records (e.g. Carroll 2018: 166, see also OSM), permit space for conflicting interpretations of *tophets* (e.g. Smith *et al.* 2013; Schwartz *et al.* 2017).

Here, we take a different approach to interpreting the human remains found within these contexts. Inspired by the life-course approach, we explore the lives and deaths of 12 cremated infants and children found at the *tophet* of Zita (also spelled Zitha), Tunisia (Figure 1)—an urn-field within an urban mound inhabited from the fifth century BC to AD 450 (Ben Tahar *et al.* 2021; Kaufman *et al.* 2021). We go beyond questions of the presence or absence of infanticide in this *tophet* to examine aspects related to health fragility and remembrance. With this aim in mind, we investigated: 1) the pathological conditions present in the infants and children at Zita; 2) the possible causes of these conditions and what they can tell us about the lives of these young individuals; and 3) how the infants and children were treated after death.

The life-course approach explores "human life as a result of interrelated and cumulative events over the timeframe of individuals, as well as over generations at the community level" (Agarwal 2016: 130). This approach combines concepts from anthropology, sociology, psychology and history (Inglis & Halcrow 2018) and connects individuals with the historical and socioeconomic contexts in which they lived (Gilchrist 2012). Infants and children are not distinct entities; their social and physiological destinies are subjectively intertwined with their caregivers and social groups (Gowland & Halcrow 2020). The role and significance of infancy and childhood varies among cultural traditions and is usually linked to social and cultural factors, especially morbidity (the state of being unhealthy or symptomatic for a disease or condition) and mortality (the likelihood of death) (Montgomery 2008). Health can shape the experience of infants and children, how their personhood is perceived and their overall life and mortality. Building on the life-course approach, our research combines biological and archaeological data to contextualise these relationships-between child and caregiver, between health and society-at Zita. Posthumous treatment of the body is reconstructed through the analysis of thermal alterations, skeletal placement within the urns and archaeological context, to explore the practices of burial and remembrance. Such combined analysis and contextualisation allows for a deeper exploration of these individuals and their place in the broader social and economic setting of Zita.

### The tophet at Zita

Zita comprises an urban mound of at least 34ha positioned along an ancient trade route from Carthage, in present-day Tunisia, to Lepcis Magna in what is now Libya. The site was occupied from *c*. 425 BC–AD 450 (Ben Tahar *et al.* 2021; Kaufman *et al.* 2021).



Figure 1. Satellite image of the archaeological site of Zita and photograph showing part of the tophet at Zita (image by Hans Barnard and photograph by Brett Kaufman; measured co-ordinates are projected onto UTM zone 32S (N) of the WGS84 geoid (satellite image courtesy of Google Earth)).

938

The tophet is large and well-preserved and was initially identified from surface finds of more than 600 votive stelae (Drine 1991; Drine & Ferjaoui 1991). Targeted excavations of the area yielded 24 undisturbed urns-only 12 of which were analysed due to time and budget constraints-associated with upright stelae facing roughly eastward, plastered basins and pit features containing burned bone, unguentaria (small ceramic or glass bottles) and bowls. Archaeological information generated from the tophet and the overall site allows a glimpse of variation in funeral rituals conducted by the Neo-Punic population at an individual and communal level ('Neo-Punic' here denoting the cultural era of Phoenician descendants and neighbouring groups in North Africa following the fall of Carthage; Kaufman et al. 2021). Chronological determinations from the ceramic assemblage indicate that examined burials were deposited from around 50-30 BC to c. AD 100 (Ben-Tahar et al. 2021), with all the urns dating to after the destruction of the Carthaginian state, akin to a few other Neo-Punic tophets (McCarty 2013). Ceramic vessels dating to c. AD 200 provide evidence that the tophet continued to be visited and maintained after the cessation of ritual deposition. Excavations, survey and historical surface collections indicate that the area was preserved into the Roman era, with the addition, during this period, of iconography and what may be Latinised inscriptions to ancient Semitic deities (Berger 1905; Kaufman et al. 2021).

### Materials and methods

We analysed bone and bone fragments from nine urns and three pit features (Table S1), all of which represent secondary cremation deposits—deposits created after the removal of material from the primary cremation location (Cerezo-Román 2015). Radiographs of complete urns



Figure 2. Micro-excavation of urn L. 1025 (photograph by Jessica Cerezo-Román).

with intact contents were made to identify the locations of bones (Figure S1) and these urns were subsequently microexcavated in the laboratory at the Musée de Zarzis in Tunisia (Figures 2 & 3). This allowed for the reconstruction of bone placement inside the urn.

Following micro-excavation and cleaning, standard protocols for osteological data collection were followed (Buikstra & Ubelaker 1994; Cunningham et al. 2016). Detailed methods are available in the OSM and, in brief, involved the compilation of a full skeletal inventory, bone metrics and morphological observations. Age-at-death was estimated following accepted standards (Buikstra & Ubelaker 1994; AlQahtani et al. 2010; Cunningham et al. 2016; see OSM). When present, evidence of pathological conditions and skeletal trauma were also recorded using



Figure 3. Ulna from urn L. 1025 (pictured in Figure 2). The warping of the distal end (towards the right of the image) is caused by fire (figure by Jessica Cerezo-Román).

accepted protocols (Buikstra & Ubelaker 1994; Buikstra 2019), which involved a detailed account of the location, extent, severity and type of new bone formation (see OSM). Thermal alterations limited some differential diagnoses of pathologies and trauma, but enough skeletal material remained to make assessments based upon lesion distribution and skeletal elements present. Thermal alterations to osseous material and body manipulation were analysed according to the variables of predominant colour, degree of shrinkage, maximum length measurements, degree and pattern of fracture and cremation weights.

# Results

A total of 12 individuals was identified: seven infants (less than 2 years at death) in urns, two children (2 to 12 years at death) in urns, two children in pit features and one potentially slightly older individual (12 years  $\pm$  2.5 months) in a pit feature (Table 1). All the deposits contained only one individual, based on the skeletal elements that were present, lack of duplication of bone type and ontogenetic ages. No evidence of ante- or perimortem trauma is identifiable in any individual. Nine individuals show changes to bone structure or morphology that could be suggestive of scurvy, a condition caused by a deficiency of vitamin C and characterised by the micro-haemorrhaging of blood vessels that leads to patches of new bone formation throughout the body (Figure 4).

Two individuals have skeletal pathologies related to respiratory tract infection (Figures 5 & 6) and abnormal bone growth on the internal surface of the cranium (the endocranium) associated with inflammation or haemorrhaging of the meningeal vessels that surround the brain (Figure 7). Nine individuals have pathological lesions suggestive of anaemia, a condition that affects the ability of red blood cells to transport oxygen around the bones of the cranial vault (porotic hyperostosis) (Figure 8), while three individuals have just porotic hyperostosis (included here is individual L. 2120). Furthermore, one individual has just cribra orbitalia and one individual has cribra orbitalia and a band of decreased enamel thickness (enamel hypoplasia) on the lower left permanent canine (Tables 1 & S1). Nine individuals also present periostitis of nonspecific origin (identified osteologically as new bone that forms on the outer surface of bones in response to inflammation of the overlying tissue—the periosteum) (Figures 3 & 9, see also Table S1 for more detail).

The individual deposits contained most of the skeletal elements, suggesting that the skeletal elements were thoroughly collected from the pyres and the deposits contained fairly complete bodies of individuals. In general, all the skeletal areas of the body were represented at some level. The appearance of the bones is consistent with their being burned with flesh present or moisture in the bones: the remains were warped and they exhibited horizontal,

<sup>©</sup> The Author(s), 2024. Published by Cambridge University Press on behalf of Antiquity Publications Ltd

Burial type	Age-at-death categories	Scurvy	Anaemia (possible iron deficiency anaemia, thalassemia)	Periostitis of nonspecific origin	Endocranial abnormal bone growth	Enamel hypoplasia	Respiratory tract infection
Urn L. 1023	Infant: newborn ± 2 months	Suggestive active	active	active			
Urn L. 1025	Infant: 4.5 months ± 3 months	Strongly suggestive healed and active	active	active	healed and active, with vascular impressions		
Urn L. 1033	Infant: 4.5 months ± 3 months	Diagnostic active and healed	active	active and healed			
Urn L. 2064	Infant: 18 months ± 6 months to 2 years ± 8 months	Diagnostic mainly healed	mainly healed	mainly healed			
Urn L. 2068	Infant: 10.5 months ± 3 months	Suggestive healed and active	active	active			
Urn L. 2099	Child: 7.5 years ± 3 months		active			present	active and healed
Urn L. 2120	Infant: ≥ newborn ± 2 months	Diagnostic healed and active	active	active			active and healed
Urn L. 2141	Infant: 9 months ± 3 months	Strongly suggestive healed and active	active		healed and active, without with vascular impressions		(Continued

Table 1. Estimated age and pathology of cremated infants and children at Zita. Individuals with an estimated age-at-death of less than two years are considered 'infants', while those between 2 and 12 years are considered 'children'. For scurvy, lesions are classified as suggestive or diagnostic following Snoddy (2018). For more detailed differential diagnoses of pathological lesions, see OSM.

941

The life and death of cremated infants and children from the Neo-Punic tophet at Zita, Tunisia

Table 1. (Conti	inued)
-----------------	--------

Estimated age and pathology of cremated infants and children at Zita. Individuals with an estimated age-at-death of less than two years are considered 'infants', while those between 2 and 12 years are considered 'children'. For scurvy, lesions are classified as suggestive or diagnostic following Snoddy (2018). For more detailed differential diagnoses of pathological lesions, see OSM.

Burial type	Age-at-death categories	Scurvy	Anaemia (possible iron deficiency anaemia, thalassemia)	Periostitis of nonspecific origin	Endocranial abnormal bone growth	Enamel hypoplasia	Respiratory tract infection
Urn L. 2153	Child: 5.5 years ± 3 months	Suggestive healed and active	active	healed and active			
Secondary cremation L. 1008	Child: 2 to 12 years	Strongly suggestive healed		healed and active	healed, with vascular impressions		
Secondary cremation L. 1020	12 years ± 2.5 months						
Secondary cremation L. 1016	Child: 2 to 12 years						

Jessica I. Cerezo-Román et al.

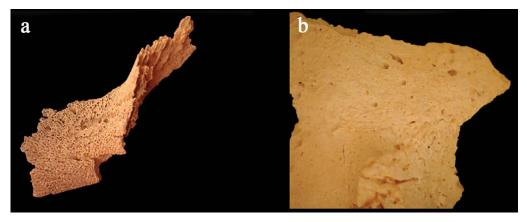

Figure 4. Pathological changes to bone possibly associated with scurvy: a) maxilla from urn L. 1033 showing active abnormal woven bone on the anterior surface; b) sphenoid from urn L. 2064 showing abnormal micro- and macroporosity (figure by Jessica Cerezo-Román).

vertical and concentric fractures caused by the fire. Depending on the duration of and exposure to the fire, bone colour changes, from unburned ivory colour to brown and black in light and partially burned remains exposed to temperatures over 300±50°C to less than 500±50°C (Ellingham *et al.* 2015). Initial calcination of the bone causes a wide range of grey colouring that is usually associated with temperatures higher than 500±50°C to less than 700±50°C. Full calcination is associated with white and blue colours and is seen in temperatures over 700±50°C (Ellingham *et al.* 2015). Eleven of the 12 individuals were cremated at a high temperature and/or for a long time (Figure 10). Bones burned at high temperatures and/or for a long time usually are white in colour, calcined, warped and present concentric, vertical and horizontal fractures caused by fire. One individual (feature 1023) presented a mix of burned and unburned skeletal elements.

Following cremation, the bones and ashes were placed in urns or pits. Infants are represented by fewer bone fragments than children (Table 2). Eight of the nine individuals excavated from the urns were not placed in anatomical order inside the urns after cremation

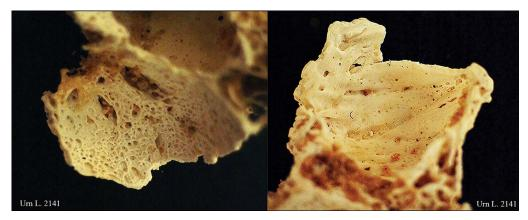

Figure 5. Maxillary sinuses with active (left) and healed (right) periosteal reactions (figure by Jessica Cerezo-Román).

#### Jessica I. Cerezo-Román et al.



Figure 6. Active (urns L. 1033 and L. 1025) and healed (urn L. 2068) periosteal reactions on rib shafts (figure by Jessica Cerezo-Román).



Figure 7. Endocranial new bone growth showing grooves associated with the meningeal blood vessels (figure by Jessica Cerezo-Román).

(Figures 1–3, Table S3). The skeletal elements were concentrated in the middle and on the bottom of the urns. In one urn (L. 2064), the long bones were placed first, followed by the axial and cranial bones. In two instances (L. 1025 in Figure S1 and L. 2099), the bottom of the urn appears to have been intentionally lined with sand before the remains were placed inside (Table S2). For detailed osteological and thermal alterations analyses, see the OSM.

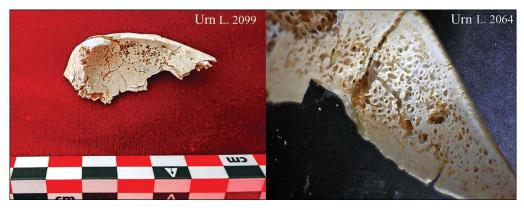

Figure 8. Examples of cribra orbitalia (figure by Jessica Cerezo-Román).



Figure 9. Examples of periosteal reactions: urn L. 1023 tibia shaft with active periosteal reaction, urn L. 1025 humeri shaft with active periosteal reaction and urn L. 1008 unidentified long bone with active periosteal reaction (figure by authors).

# Discussion

Across various cultures, archaeological, ethnographic and historical claims of infant sacrifice are often associated with contexts showing high infant mortality (Smith & Kahila 1992; Lee 1994; Mays 2014) and focus on emotional detachment by the parents

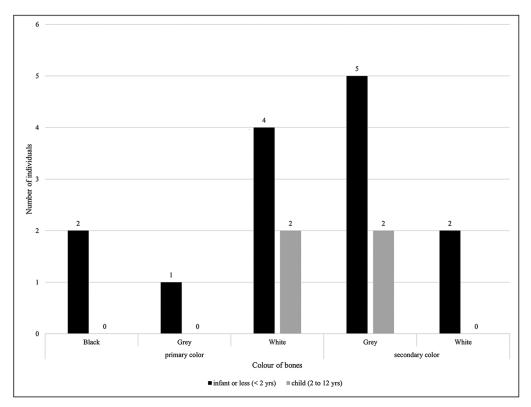

Figure 10. Colour of infant and child bones at Zita. Depending on the duration of and exposure to the fire, bone colour changes from unburned to brown, black, grey and finally white when the bones are calcined and have been exposed to the fire for a long time or high temperature (figure by Jessica Cerezo-Román).

	]	Infants	Children		
	Bone weight (g)	Maximum length (mm)	Bone weight (g)	Maximum length (mm)	
N	7	7	2	2	
Mean	53.2	47.2	378.6	85.1	
Std. error of mean	16.3	6.8	222.5	30.5	
Std. deviation	43.2	17.9	314.7	43.2	
Variance	1870.4	323.8	99057	1862.9	
Range	129.1	56.9	445.1	61.0	
Minimum	10.9	26.9	156.1	54.6	
Maximum	140.0	83.8	601.2	115.6	

Table 2. Bone weights and maximum length
--

(Cannon & Cook 2015) and detachment from emotional distress in the wider community (Carroll 2011). Historical records detail many ways in which infants were killed or disposed of, such as exposure, neglect, drowning, smothering or trauma (Scott 1999). Few of these would leave any archaeological traces or direct evidence on the bones. We did not find direct evidence of perimortem trauma or violence on the remains of the Zita infants or children. We did, however, identify evidence of poor health at a systemic level, which likely reduced their quality of life and may have contributed to their deaths.

At Zita, the relatively good state of preservation of the cremated bones allowed assessment of pathological conditions. While the life-course approach often centres on how early stages of life affect later stages—both across an individual life and throughout generations—we build on this framework and use a longitudinal perspective of the individuals to explore some key aspects of their life, principally their health and how these likely had an impact on their treatment in death. The individuals that died young had experienced health problems that were of sufficient duration and intensity to leave marks on their skeleton, allowing us to reconstruct some of their impact through time (Wood *et al.* 1992). Most of the infants and children at Zita suffered from poor health or disease during their life and around the time of death. Of the 12 individuals analysed, seven infants and three children demonstrate pathological alterations to bones consistent with scurvy, anaemia and physiological stress or infection and many of these lesions were active when they died.

A total of nine individuals present evidence that is suggestive of scurvy, a condition caused by a deficiency of vitamin C that may reflect the individual's and their mother's nutritional deficiencies. Skeletal lesions appear only in advanced cases of scurvy (Brickley *et al.* 2020: 43–74). From a life-course perspective, it is very likely that these children and their breast-feeding mothers were undernourished. The age of weaning could also have influenced and possibly exacerbated any nutritional deficiencies. Moses and colleagues (2019) examined zooarchaeological material from Zita contemporaneous with the *tophet* and none of the animals identified are good sources of vitamin C. Macrobotanical remains from Zita identified olives, colocynth, grapes, wheat and barley (Kaufman *et al.* 2021). Of these, only grapes and olives are a source of vitamin C, but it is possible that both were processed for export (as wine and oil, respectively) as Zita was enfolded within the Roman industrialised export economy.

<sup>©</sup> The Author(s), 2024. Published by Cambridge University Press on behalf of Antiquity Publications Ltd

Under these circumstances, local access to these staples, and the key micronutrients they contain, may have been limited.

Infants and children with scurvy are highly susceptible to secondary infections and usually have comorbidities, such as anaemia and vitamin D deficiency (Lewis 2018). Six individuals had cribra orbitalia and two individuals (L. 1025 and L. 1008) had 'hair-on-end' lesions in the bones of the cranial vault typical of anaemia (Tables 1 & S1). These last two individuals also have abnormal endocranial bone growth consistent with inflammation or haemorrhaging of the meningeal vessels (Schultz 2001; see Table 1 and OSM). This type of pathological lesion could be associated with meningitis (see OSM) but may also form as a primary or secondary response to bacterial infections (including otitis media, measles, typhoid fever, tuberculosis and pneumonia; Kim-Farley 1993) and haemorrhaging of the *dura mater* (the outermost layer of connective tissue that surrounds and protects the brain) arising from vitamin C deficiencies or minor trauma can also cause similar lesions (Cecconi *et al.* 2007; Lewis 2018). Individuals L. 1025 and L. 1008, therefore, likely had comorbidity of anaemia and scurvy, associated with vitamin C deficiency.

Several individuals show healed and active subperiosteal reactions likely related to periostitis of nonspecific origins (see OSM) in addition to the previously mentioned manifestations of scurvy. Subperiosteal new bone formation in the bones of individuals younger than four years is challenging to interpret because normal appositional growth—whereby bone diameter is increased through the surface deposition of new bone tissue—produces a similar appearance on the bone surface as active periosteal reaction deposits associated with pathological conditions (Kwong *et al.* 2004; Lewis 2018). Consideration of the location, severity (thicker than 2mm) and expression of subperiosteal new bone formation does, however, suggest that many of the active deposits are pathological in origin (De Silva *et al.* 2003; Kwong *et al.* 2004; Weston 2008; Rittemard *et al.* 2019). At Zita, the majority of infants and children with subperiosteal reactions also displayed skeletal manifestations associated with scurvy, suggesting that these lesions could be associated.

Anaemia could be inferred from skeletal changes in nine individuals, possibly caused by thalassemia, dietary iron deficiency or malaria. Due to the high degree of fragmentation of the bones it was not possible to narrow down the cause(s) of the anaemia. Zooarchaeological and macrobotanical analyses at Zita suggest that sources of protein and iron were locally available, including livestock, olives, wheat, grapes and the Atlas pistachio (*Pistacia atlantica*) (Kaufman *et al.* 2021). At the Roman site of Leptiminus, stable isotope analysis of human skeletal remains found that breastfeeding children, and potentially also mothers and wet nurses, consumed a different diet from the rest of the population (Keenleyside *et al.* 2009). At Zita, we suggest that either proteins and iron were not regularly consumed by infants and children, and maybe also their mothers or wet nurses, or that other causes of iron deficiencies existed, such as parasitic infections, thalassemia or malaria.

One child (L. 2099) had cribra orbitalia and enamel hypoplasia. Based on the location of the hypoplastic lesion on the crown of the left mandibular canine, this individual likely experienced a period of stress in early childhood—2.5 to 4.5 years  $\pm$  3 months (AlQahtani *et al.* 2010)—possibly related to problems during weaning. However, this child possibly also suffered from scurvy, anaemia and infections of the respiratory tract (the latter diagnosis being based on small areas of micro- and macroporosity on the left side of the nasal cavity;

<sup>©</sup> The Author(s), 2024. Published by Cambridge University Press on behalf of Antiquity Publications Ltd

Tables 1 & S1), any of which could have contributed to physiological stress in early childhood.

Further evidence of respiratory tract infection was found in infant L. 2120, who had active and healed woven bone on one rib (Kroegel & Antony 1997; Davies-Barrett *et al.* 2021). Poor air quality or bacterial and viral infections of the sinuses and respiratory tract are factors that contribute to osteological changes in the thorax and the frontal and maxillary sinuses (Boocock *et al.* 1995; Davies-Barrett *et al.* 2021). Although unlikely, other diseases that manifest similar pathological changes—such as leprosy, nasal polyps, trauma, asthma and fungal allergies (Hamilos 2000)—cannot be ruled out. Kaufman and colleagues (2021) found evidence for the extensive production of metals, ceramics (including amphorae for wine and olive oil export) and charcoal at Zita, representing an overall increase in the pace of industrialisation. These activities probably produced excessive smoke that would have been routinely inhabitants of the site. Based on the broader archaeological context and pathological changes, an overall degradation in air quality and an increase in pollution were possible factors in the development of respiratory tract infections in infants and children at Zita.

Several studies have argued that infant and childhood mortality patterns are better understood within a specific social and environmental context (e.g. Hodson 2017). At Zita, it is evident that many individuals suffered from poor nutrition and poor health at the time of death. The exact cause(s) of many of the lesions is unclear, as are the specific infections from which they suffered and, ultimately, what contributed to their deaths. It is clear, however, that the infants and children buried at this site had severe health problems at the time of death.

Publications that include osteological analysis of human remains from the Mediterranean region in the first millennia BC and AD are limited but some serve as useful comparisons for our data. At the *tophet* of Dougga in northern Tunisia, for example, no evidence of trauma was found in the cremated remains of infants (Aounallah *et al.* 2020). Adults from the nearby Roman site of Pupput had cribra orbitalia and joint disease was also observed in their vertebrae (Aïcha & Griesheimer 2004), while low frequencies of enamel hypoplasia, cribra orbitalia and possibly rickets were also found in adults at Leptiminus (Stirling *et al.* 2001), suggesting that health problems experienced at some Roman sites were of a sufficient degree to leave marks in the skeletons of some individuals, albeit in low frequencies.

On the other hand, high levels of pathological conditions have been found in uncremated infants and children from the suburbs of Roman sites in Britain (e.g. Fairgrieve & Molto 2000; Catalano *et al.* 2001; Carroll 2018; Killgrove 2020). Poor sanitary conditions and osteological indicators of infectious diseases have been observed in other contemporaneous sites, such as Pompeii and Ostia in Italy (Scobie 1986; Schwartz *et al.* 2017; Carroll 2018), and similar conditions at Zita could have contributed to a high rate of infant mortality. Cholera, dysentery, gastroenteritis, malaria and smallpox, among many others, could have been present in the broader region and had an influence on infant mortality (Schwartz *et al.* 2017; Killgrove 2020). The manner of death of the infants and children at Zita cannot be established; there is no evidence of perimortem trauma, or violence, but it is likely that poor health was a major contributor to their demise.

If child sacrifice was practiced at Zita, then it is possible that sick children could have been sacrificed preferentially over healthy children, thereby introducing bias into our data, but

<sup>©</sup> The Author(s), 2024. Published by Cambridge University Press on behalf of Antiquity Publications Ltd

conclusive evidence for sacrifice has not yet been uncovered. Whether the infants and children were sacrificed or not, the urns filled with cremated bone represent only one stage of the funeral process. Cremation rituals include many events and practices involving a series of decisions made before, during and after the cremation. In *tophet* remains, only the last stage of this process—the burial—is preserved, usually with a votive stela (some with signs of fire) on top or nearby that may or may not have been used as a burial marker (Figures S1 & S2).

The selection of cremation as a funeral treatment and the placement of the burned remains in vessels seems to be predominantly associated with infants and children in Punic contexts. Cremation became more common from the first to the mid-third centuries AD in North Africa (Moore & Stirling 2021) and some authors suggest that the *tophet* can be viewed as a sanctuary and cemetery for infants that died of natural causes (Bénichou-Safar 2005; Schwartz *et al.* 2017). At Zita, we cannot definitively state if the *tophet* was a cemetery or a sacrificial area (or both), as no adult necropolis has yet been located and thus comparisons between adult and child burials cannot be made. There is, however, evidence of significant attention, care and investment in the treatment of the individual infants and children buried at Zita by mourners or those in charge of the funerary rituals.

Differential mortuary treatment between infants and children and older individuals has been attributed to notions of emerging personhood and the gradual integration of children into society in a variety of cross-cultural studies (e.g. Scott 1999; Norman 2002; Cannon & Cook 2015; Hodson 2017; Carroll 2018). Variation within *tophet* deposits and sanctuaries could highlight the agency of mourners and enable us to view these mourners as active agents and not just as passive individuals following rituals without resistance or alteration. Ceramic typology of the urns from Zita suggests that the *tophet* was used for at least 150 years (Ben-Tahar et al. 2021). The tophet was maintained as a sacred space well after deposits ceased, and it remains undisturbed until the present day. Following cremation, the bones were collected with almost complete recovery, placed in an urn (in nine of 12 cases) and buried with great care (Tables 2 & S2). In some instances, a bed of sand was first placed on the bottom of the vessel (L. 1025 and L. 2099), or the burial pit was carefully lined with pot sherds (Figures S2 & S3, Table S2); in others, the care with which the remains were placed inside the vessels is shown by the completeness of the fragile cremated long bones (Figure 3, Table S1). The care taken in handling the remains meant that bone preservation was sufficient to allow detailed osteological analysis.

# Conclusions

Inspired by the life-course approach, we examined the life, health and treatment in death of 12 infants and children found in the *tophet* at Zita. By exploring these burials in a more contextualised manner and not limiting the focus of our research to the presence or absence of infanticide, we were able to reconstruct a complex picture of some aspects of the life and death at Zita.

We found indications of chronic systemic health problems that potentially contributed to the deaths of these 12 individuals, health problems that were likely also present in mothers of some of the infants. The infants, children and their caregivers experienced a wide array of environmental, social and economic hardships at Zita. Following their death, these infants and children were cremated and buried with care and respect. Their burial place was maintained and left undisturbed, reflecting the social significance of these individuals, remembrance of place and individuals and the importance of the *tophet* to the society. Movement away from the Punic rural economy to an industrialised Roman surplus economy, starting in the first century AD, potentially had a substantial impact on the population of Zita. The presence of scurvy may indicate that some infants and children (and likely some adults) did not eat or did not have access to the vitamin C-rich agricultural products, such as grapes (exported as wine) and olives (exported as oil) grown nearby, a common byproduct of a colonial occupation. Increasing industrial activities would also have contributed to environmental pollution, poor air quality and sanitation problems. The overexploitation of resources to amass a surplus for export can impact the health of a population at many levels and particularly in the most vulnerable sectors of society: infants, children and nursing mothers.

### Acknowledgements

We are grateful to the Institut National du Patrimoine Tunisie for their support. All the data are available from the authors upon request.

#### Funding statement

Research was facilitated by the Institut National du Patrimoine Tunisie, with sponsorship provided by the National Geographic Society Committee for Research and Exploration (grant number 9696-15), the Cotsen Institute of Archaeology at UCLA, the Institute for Field Research, the Joukowsky Institute for Archaeology of the Ancient World at Brown University, the Institute for Cultural Heritage and History of Science & Technology at the University of Science and Technology Beijing, the National Natural Science Foundation of China (grant number 51850410507), the Rust Family Foundation and the University of Oklahoma.

### Supplementary material

To view supplementary material for this article, please visit https://doi.org/10.15184/aqy. 2024.85.

### References

AGARWAL, S. 2016. Bone morphologies and histories: life course approaches in bioarchaeology. *American Journal of Physical Anthropology* 159: 130–49. https://doi.org/10.1002/ajpa.22905

AïCHA, B. & M. GRIESHEIMER. 2004. *La nécropole romaine de Pupput*. Rome: École française de Rome.

ALQAHTANI, S., M. HECTOR & H. LIVERSIDGE. 2010. Brief communication: the London atlas of human tooth development and eruption. *American*  Journal of Physical Anthropology 142: 481–90. https://doi.org/10.1002/ajpa.21258 AOUNALIAH, S. *et al.* 2020. L'aire sacrée de Baal Hammon – Saturne à Dougga. *Antiquités* 

*Africaines* 56: 245–73. https://doi.org/10.4000/antafr.2973

BENICHOU-SAFAR, H. 2004. Le tophet de Salammbô à Carthage. Essai de reconstitution, Rome, 2004 (Collection de l'École française de Rome 342). Rome: École française de Rome.

 2005. Un au-delà pour les enfants carthaginois incinérés? *Ktèma* 30: 123–36.

- BEN TAHAR, S., A. DRINE, B. KAUFMAN & H. BARNARD. 2021. Zita from the fifth century BCE to the second century CE: the ceramic evidence. *Carthage Studies* 12: 81–184.
- BERGER, P. 1905. Une inscription néopunique de Ziane et des marques d'ouvriers peintes sur des Citernes de Roogga (Tunisie). Comptes Rendus des Séances de l'Académie des Inscriptions et Belles-Lettres 49: 388–89.

BOOCOCK, P., C. ROBERTS & K. MANCHESTER. 1995. Maxillary sinusitis in Medieval Chichester, England. American Journal of Physical Anthropology 98: 483–95. https://doi.org/10.1002/ajpa.1330980408

BRICKLEY, M., R. IVES & S. MAYS. 2020. The bioarchaeology of metabolic bone disease. London: Academic.

BUIKSTRA, J. (ed.) 2019. Ortner's identification of pathological conditions in human skeletal remains. London: Academic Press.

BUIKSTRA, J. & D. UBELAKER. 1994. Standards for data collection from human skeletal remains (Arkansas Archeological Survey Research Series 44). Fayetteville: Arkansas Archaeology Survey.

CANNON, A. & K. COOK. 2015. Infant death and the archaeology of grief. *Cambridge Archaeological Journal* 25: 399–416. https://doi.org/10.1017/S0959774315000049

CARROLL, M. 2011. Infant death and burials in Roman Italy. *Journal of Roman Archaeology* 24: 99–120. https://doi.org/10.1017/S1047759400003329

 2018. Infancy and earliest childhood in the Roman world: 'a fragment of time'. Oxford: Oxford University Press.

CATALANO, P., S. MINOZZI & W. PANTANO. 2001. Le necropoli romane di età imperiale: un contributo all'interpretazione del popolamento e della qualità della vita nell'antica Roma, in L. Quilici & S. Quilici Gigli (ed.) *Urbanizzazione delle Campagne nell'Italia Antica*: 127–37. Rome: L'Erma di Bretschneider.

CECCONI, E., F. MALLEGNI & R. D'ANASTASIO. 2007. Endocranial lesions in a subadult of the cemetery of San Sebastiano's Church, Saluzzo, Piedmont, Italy (XV century). *Journal of Paleopathology* 19: 11–18.

CEREZO-ROMÁN, J. 2015. Unpacking personhood and identity in the Hohokam area of southern Arizona. *American Antiquity* 80: 353–75. https://doi.org/10.7183/0002-7316.80.2.353 CUNNINGHAM, C., L. SCHEUER & S. BLACK. 2016. Developmental juvenile osteology. London: Academic Press.

D'ANDREA, B. 2014. I tofet del Nord Africa dall'età Arcaica all'età Romana (VIII sec. a. C.- II sec. d. C.). Pisa: Fabrizio Serra.

DAVIES-BARRETT, A., L. OWENS & P. EECKHOUT. 2021. Paleopathology of the Ychsma: evidence of respiratory disease during the Late Intermediate Period (AD 1000–1476) at the central coastal site of Pachacamac, Peru. *International Journal of Paleopathology* 34: 63–75. https://doi.org/10.1016/j.ijpp.2021.06.001

DE SILVA, P., G. EVANS-JONES, A. WRIGHT & R. HENDERSON. 2003. Physiological periostitis: a potential pitfall. *Archives of Disease in Childhood* 88: 1124–25.

https://doi.org/10.1136/adc.88.12.1124

DRINE, A. 1991. Note sur le site de Zita (Hr Zian) à Zarzis. *Reppal* 6: 17–30.

DRINE, A. & A. FERJAOUI. 1991. Présentation des stèles votives découvertes à Zian Tunisie, in M. Fantar and M. Ghaki (ed.) Actes du IIIe Congrès International des Etudes Phéniciennes et Puniques: 396–400. Tunis: Institut National du Patrimoine Tunisie.

ELLINGHAM, S.T., T.J. THOMPSON, M. ISLAM & G. TAYLOR. 2015. Estimating temperature exposure of burnt bone: a methodological review. *Science & Justice* 55(3): 181–88.

https://doi.org/10.1016/j.scijus.2014.12.002

FAIRGRIEVE, S. & J. MOLTO. 2000. Cribra orbitalia in two temporally disjunct population samples from the Dakhleh Oasis. American Journal of Physical Anthropology 111: 319–31. https://doi.org/10.1002/(SICI)1096-8644 (200003)111:3%3C319::AID-AJPA3%3E3.0. CO;2-N

GILCHRIST, R. 2012. *Medieval life: archaeology and the life course*. Woodbridge: Boydell.

GOWLAND, R. & S. HALCROW. 2020. The mother-infant nexus in anthropology: small beginnings, significant outcomes. Cham: Springer.

HAMILOS, D. 2000. Chronic sinusitis. Journal of Allergy and Clinical Immunology 106: 213–27.

HODSON, C.M. 2017. Between roundhouse and villa: assessing perinatal and infant burials from Piddington, Northamptonshire. *Britannia* 48: 195–219.

https://doi.org/10.1017/S0068113X17000137

- INGLIS, R. & S. HALCROW. 2018. The bioarchaeology of childhood: theoretical development in the field, in P. Beauchesne & S. Agarwal (ed.) *Children and childhood in bioarchaeology*: 33–60. Gainesville: University Press of Florida. https://doi.org/10.5744/florida/ 9780813056807.003.0002
- KAUFMAN, B. et al. 2021. Quantifying surplus and sustainability in the archaeological record at the Carthaginian-Roman urban mound of Zita, Tripolitania. Current Anthropology 62: 484–97. https://doi.org/10.1086/715275
- KEENLEYSIDE, A., H. SCHWARCZ, L. STIRLING & N. BEN LAZREG. 2009. Stable isotopic evidence for diet in a Roman and Late Roman population from Leptiminus, Tunisia. *Journal of Archaeological Science* 36: 51–63. https://doi.org/10.1016/j.jas.2008.07.008
- KILLGROVE, K. 2020. Bioarchaeology in the Roman Empire, in C. Smith (ed.) *Encyclopedia of global* archaeology: 1424–32. Cham: Springer.
- KIM-FARLEY, R. 1993. Mumps, in K. Kiple (ed.) The Cambridge world history of human disease. Cambridge: Cambridge University Press.
- KROEGEL, C. & V. ANTONY. 1997. Immunobiology of pleural inflammation: potential implications for pathogenesis, diagnosis and therapy. *European Respiratory Journal* 10: 2411–18. https://doi.org/10.1183/09031936.97. 10102411
- KWONG, W., P. FRIELLO & R. SEMBA. 2004. Interactions between iron deficiency and lead poisoning: epidemiology and pathogenesis. *Science of the Total Environment* 330: 21–37. https://doi.org/10.1016/j.scitotenv.2004.03.017
- LEE, A. 1994. Attitudes and prejudices towards infanticide: Carthage, Roma and today. *Archaeological Review from Cambridge* 13: 65–79.
- LEWIS, M. 2018. Paleopathology of children: identification of pathological conditions in the human skeletal remains of non-adults. London: Academic Press.

MAYS, S. 2014. The bioarchaeology of the homicide of infants and children, in J. Thompson,
M. Alfonso-Durruty, J. Crandall & C. Larsen (ed.) *Tracing childhood: bioarchaeological investigations of early lives in antiquity*: 99–122. Gainesville: University Press of Florida. https://doi.org/10.5744/florida/ 9780813049830.003.0006

- MCCARTY, M. 2013. Continuities and contexts: the tophets of Roman Imperial-Period Africa, in P. Xella (ed.) *The tophet in the Phoenician Mediterranean*: 93–118. Verona: Essedue.
- MONTGOMERY, H. 2008. An introduction to childhood: anthropological perspectives on children's lives. Malden: Wiley-Blackwell.
- MOORE, J. & L. STIRLING. 2021. Practicalities of grief and commemoration: accounting for variation in cremation practices in *Africa Proconsularis*. *Antiquités africaines* 57: 93–116. https://doi.org/10.4000/antafr.3747
- MOSES, V., B. KAUFMAN, A. DRINE, H. BARNARD,
  S. BEN TAHAR, E. JERRAY & M. DANIELS. 2019.
  Zooarchaeological evidence for meat consumption at Zita, Tunisia, during the Punic to Roman occupations (2nd century BCE to 3rd century CE). *International Journal of Osteoarchaeology* 29: 549–59.
  https://doi.org/10.1002/oa.2751
- NORMAN, N. 2002. Death and burial of Roman children: the case of the Yasmina cemetery at Carthage, part 1, setting the stage. *Mortality* 7: 302–23.

https://doi.org/10.1080/ 1357627021000025469

- RITTEMARD, C., A. COLOMBO, P. DESBARATS, B. DUTAILLY, O. DUTOUR & H. COQUEUGNIOT. 2019. The periosteum dilemma in bioarcheology: normal growth or pathological condition? – 3D discriminating microscopic approach. *Journal of Archaeological Science: Reports* 24: 236–43. https://doi.org/10.1016/j.jasrep.2018.12.012
- SCHULTZ, M. 2001. Palaeohistopathology of bone: a new approach to the study of ancient diseases. *Yearbook of Physical Anthropology* 44: 106–47.

https://doi.org/10.1002/ajpa.10024.abs

- Schwartz, J., F. Houghton, L. Bondioli & R. Macchiarelli. 2017. Two tales of one city: data, inference and Carthaginian infant sacrifice. *Antiquity* 91: 442–54.
- https://doi.org/10.15184/aqy.2016.270 SCOBIE, A. 1986. Slums, sanitation, and mortality in

the Roman world. *Klio* 2: 399–433. https://doi.org/10.1524/klio.1986.68.68.399

- SCOTT, E. 1999. *The archaeology of infancy and infant death*. Oxford: Archaeopress.
- SMITH, P. & G. KAHILA. 1992. Identification of infanticide in archaeological sites: a case study from the Late Roman-Early Byzantine periods at

Ashkelon, Israel. *Journal of Archaeological Science* 19: 667–75.

https://doi.org/10.1016/0305-4403(92)90036-3

SMITH, P., G. AVISHAI, J. GREENE & L. STAGER. 2011. Aging cremated infants: the problem of sacrifice at the Tophet of Carthage. *Antiquity* 85: 859–74.

https://doi.org/10.1017/S0003598X00068368

- 2013. Age estimations attest to infant sacrifice at the Carthage Tophet. *Antiquity* 87: 1191–99. https://doi.org/10.1017/S0003598X00049954
- STIRLING, L., D. MATTINGLY & N. BEN LAZREG. 2001. Leptiminus (Lamta) report no. 2: the east baths, cemeteries, kilns, Venus mosaic, site museum, and other studies (Journal of Roman Archaeology Supplement 41). Portsmouth: Journal of Roman Archaeology.

VELLA, N.C. 1996. Elusive Phoenicians. Antiquity 70: 245–50.

https://doi.org/10.1017/S0003598X00083241

- WESTON, D. 2008. Investigating the specificity of periosteal reactions in pathology museum specimens. *American Journal of Physical Anthropology* 137: 48–59. https://doi.org/10.1002/ajpa.20839
- WOOD, J., G. MILNER, H. HARPENDING & K. WEISS. 1992. The osteological paradox: problems of inferring prehistoric health from skeletal samples. *Current Anthropology* 33: 343–70. https://doi.org/10.1086/204084
- XELLA, P., J. QUINN, V. MELCHIORRI & P. DOMMELEN. 2013. Phoenician bones of contention. *Antiquity* 87: 1199–207. https://doi.org/10.1017/S0003598X00049966